**a**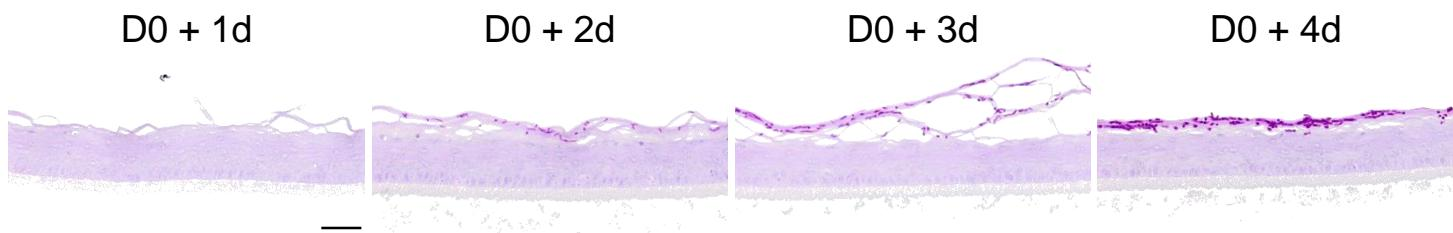 **b**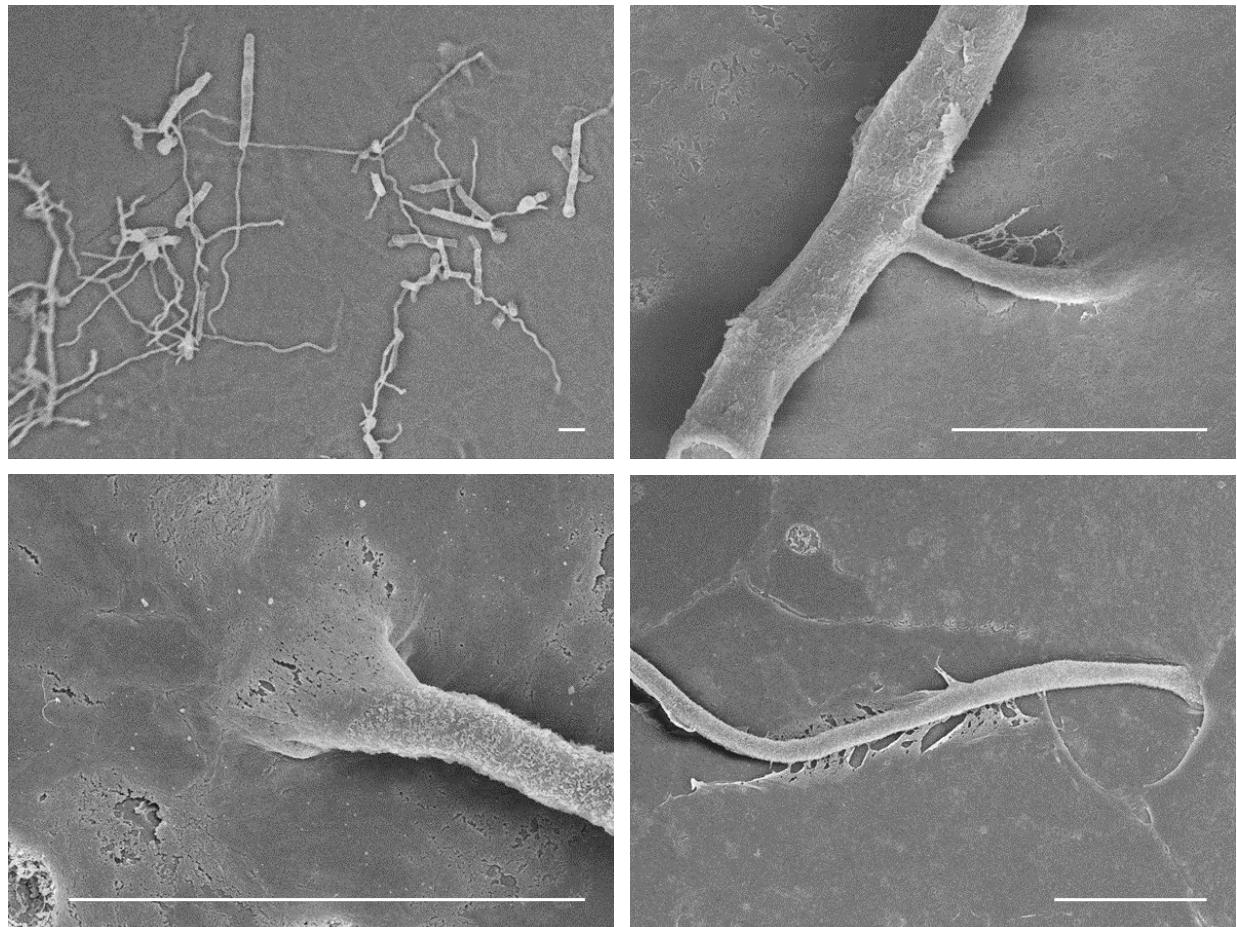 **c**

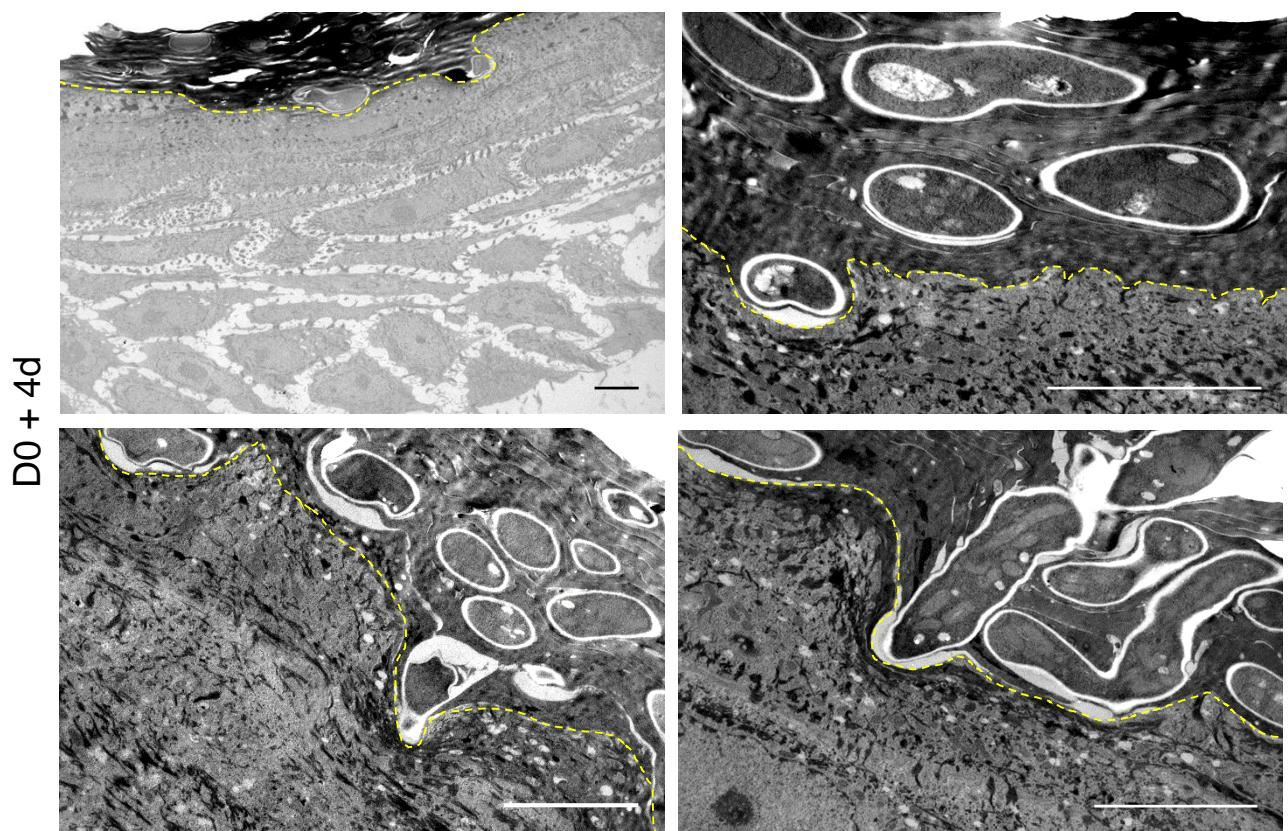

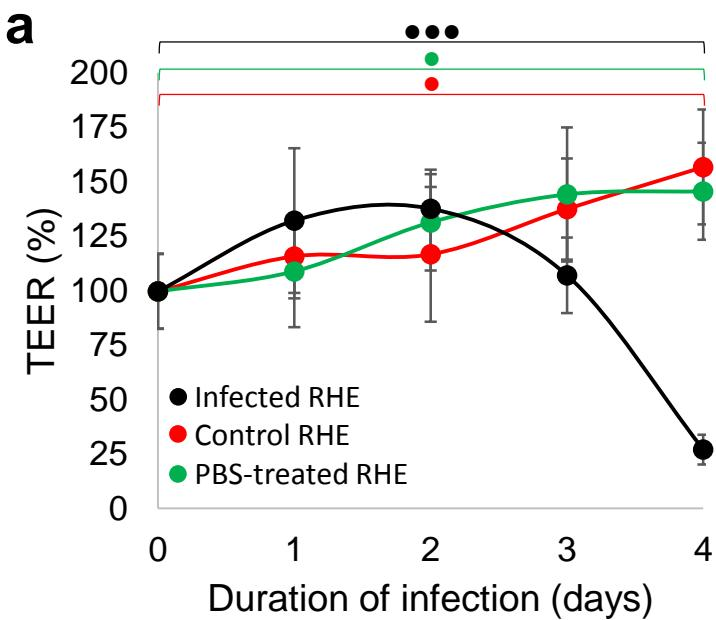

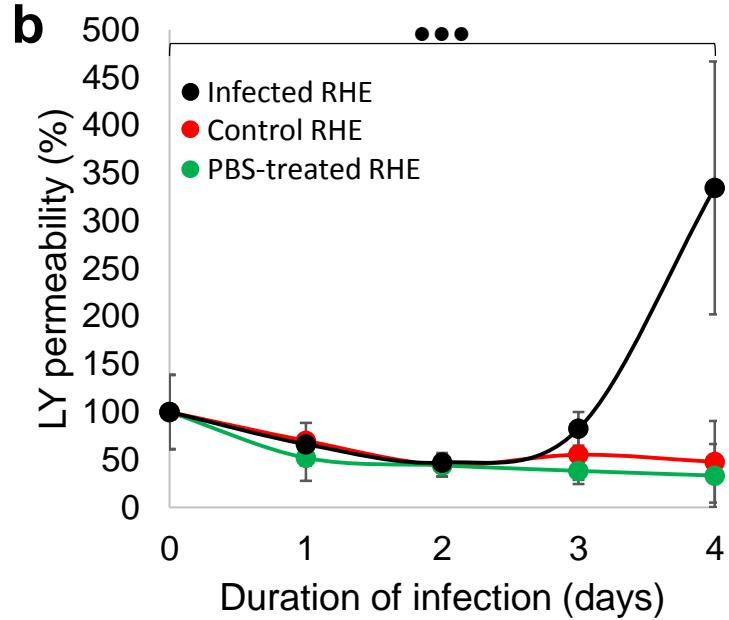

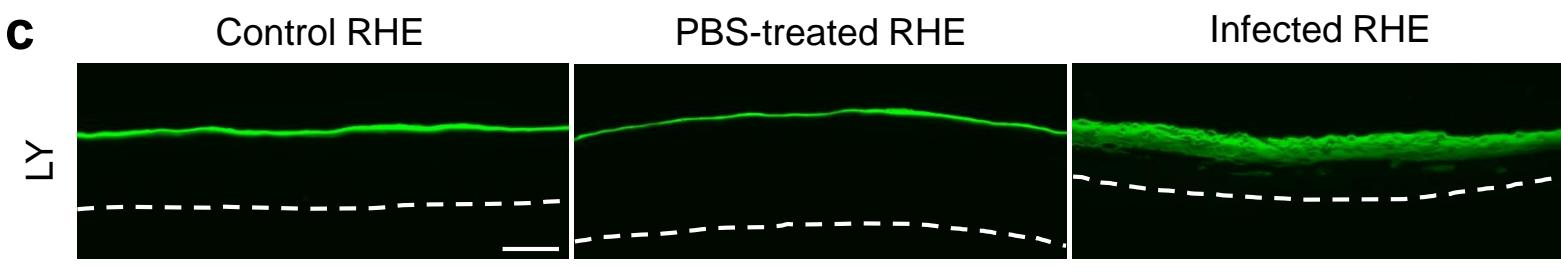

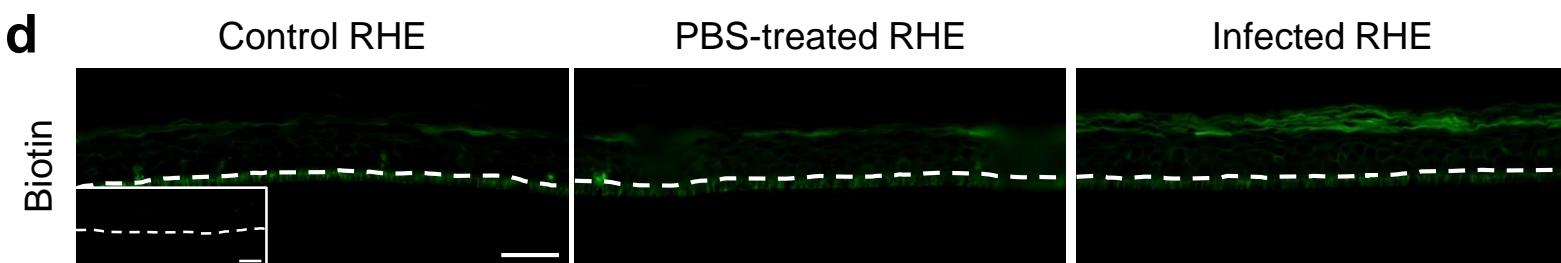

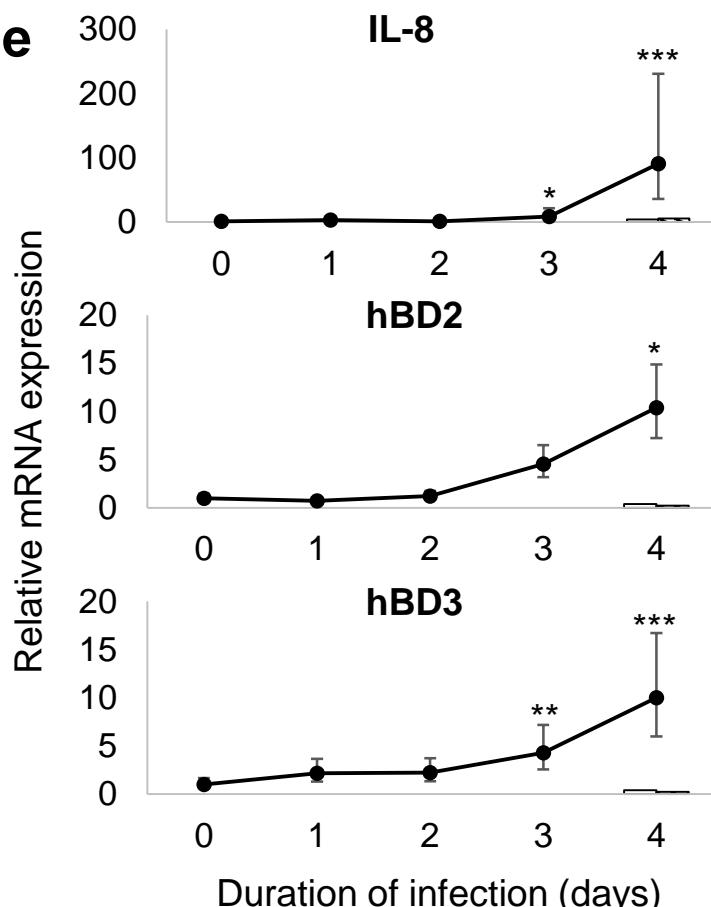

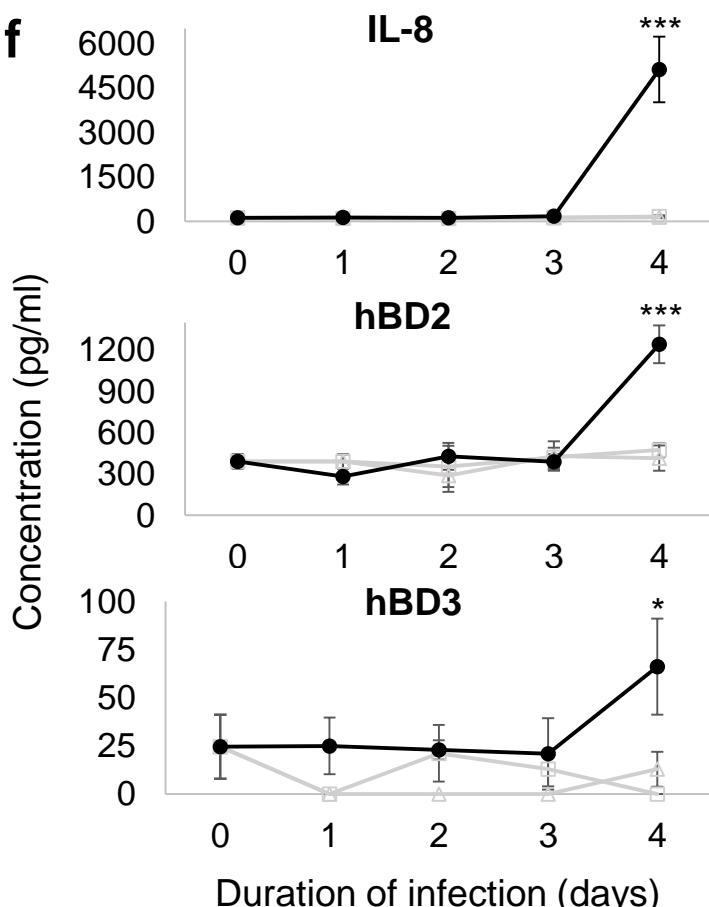

● Infected RHE □ PBS-treated RHE ▨ HK arthroconidia RHE

● Infected RHE □ Control RHE ▲ PBS-treated RHE

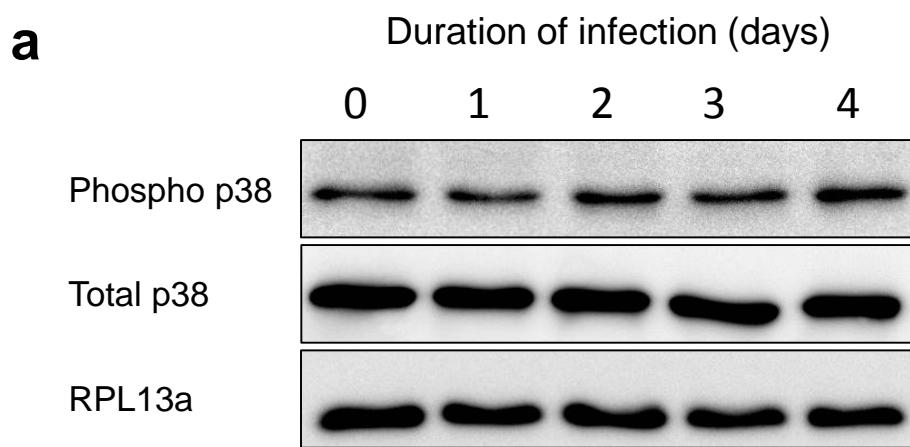

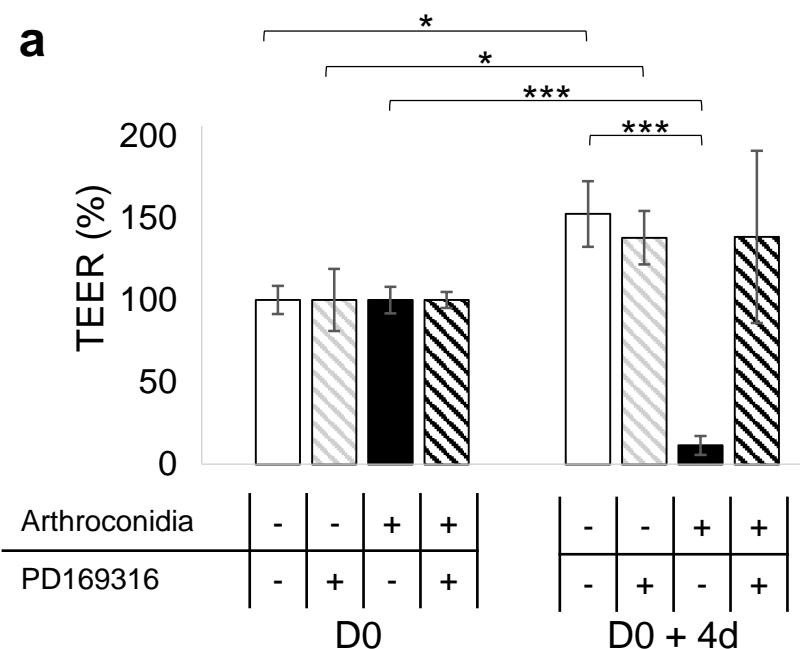

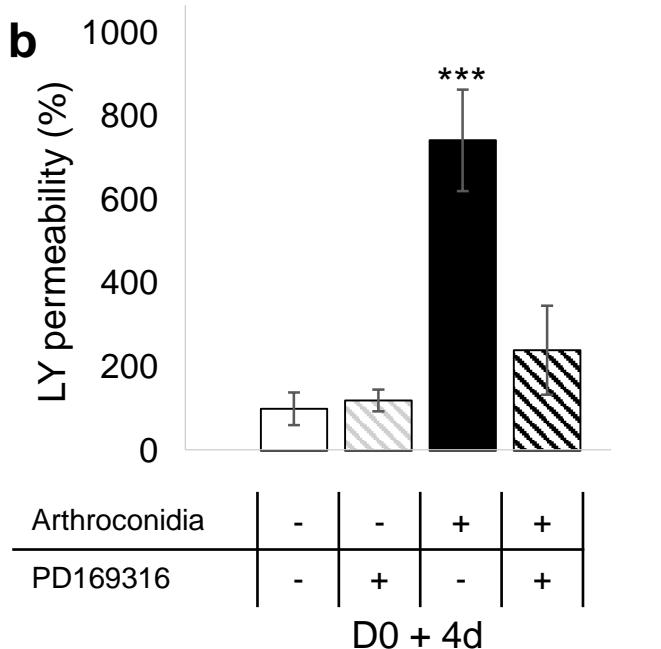

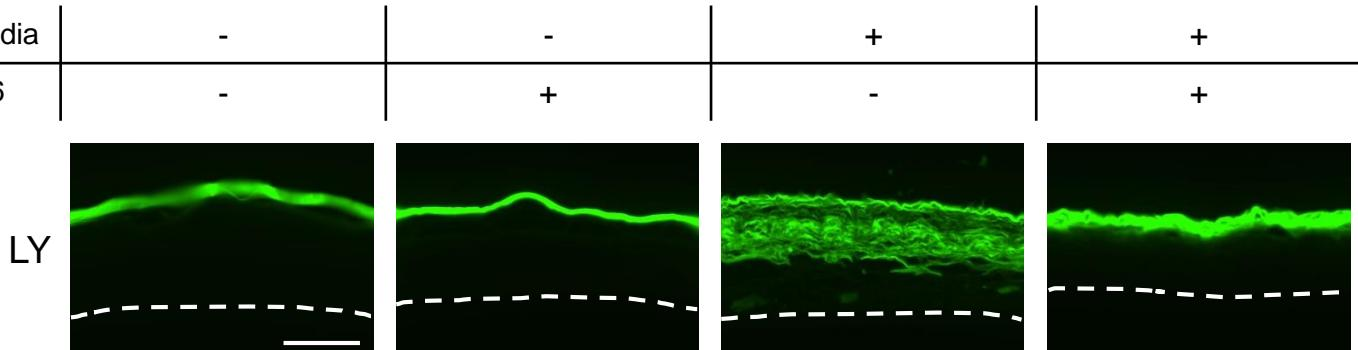

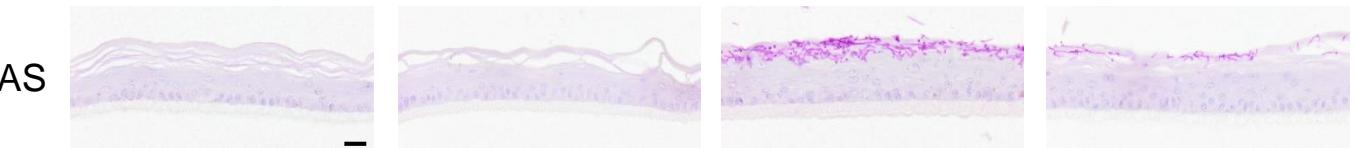

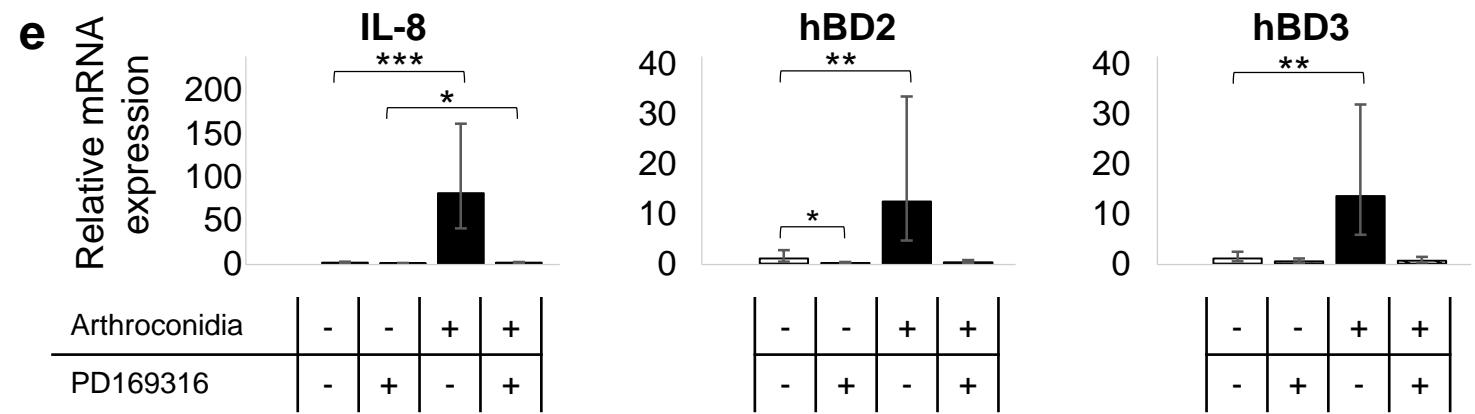

**a** *Trichophyton rubrum*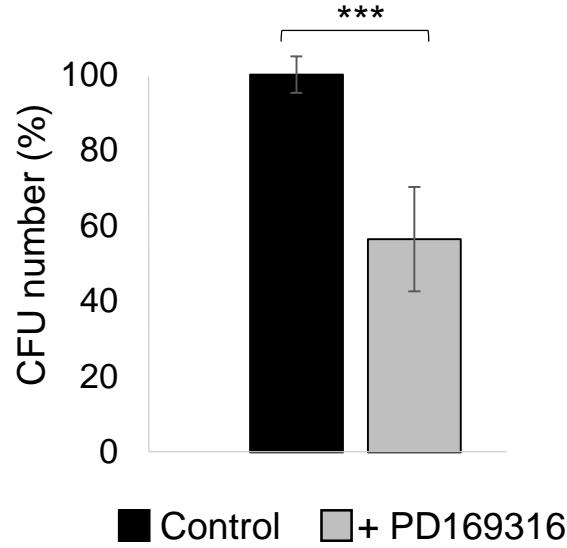 **b**

Control

+ PD169316

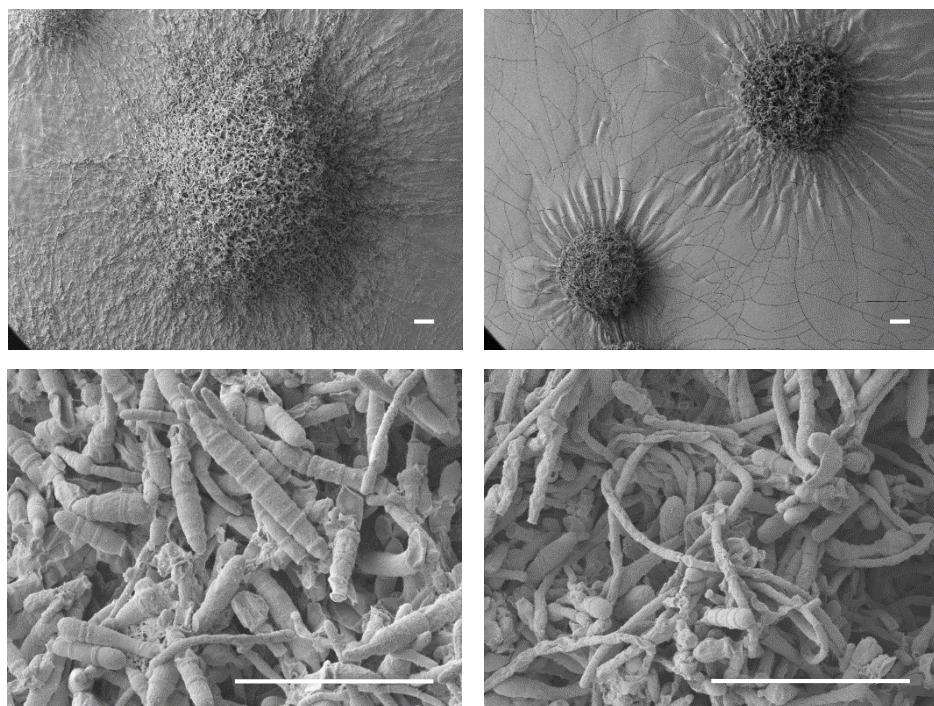

**c**

Arthroconidia

PD169316

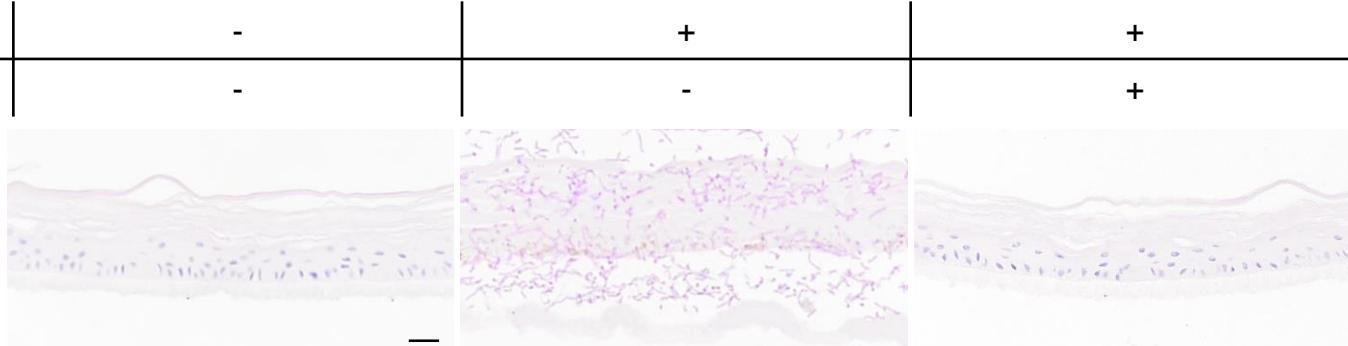

**d** *Trichophyton interdigitale*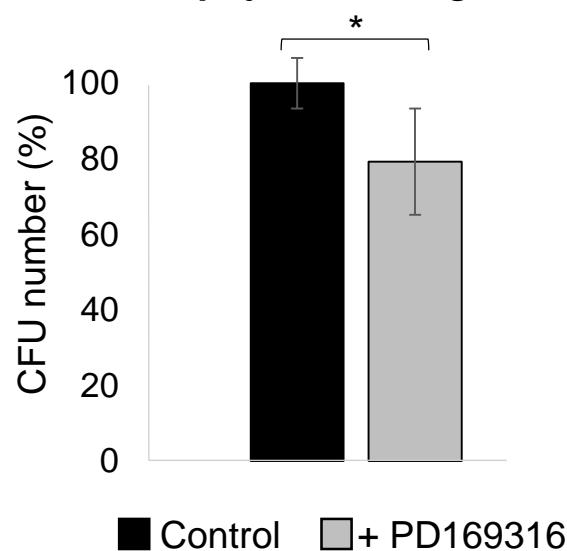 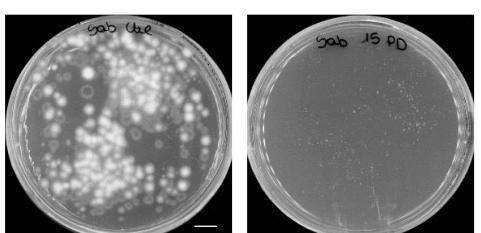 **e** *Trichophyton benhamiae*